

Neuro -Vascular Intervention

by Bi-plan DSA @ The Bangkok Hospital

Pipat Chiewvit MD¹, Dittapong Songsaeng MD¹, Anuchit Romthanthong MD¹, Nanthasak Tisavipat MD²,
Suwit Panyawong¹, Peerasak Panpeth¹, Nipaporn Mungmeuvai¹, Sukunya Krueklang¹, Pimlapat Chaiwongtorn¹

¹ Imaging Center, Bangkok Hospital, The Bangkok Hospital Group, Bangkok, Thailand.

² Neurosurgery Department, Bangkok Neuroscience Center, Bangkok Hospital Group, Bangkok, Thailand.

Case 1 : Aneurysm at carotid siphon



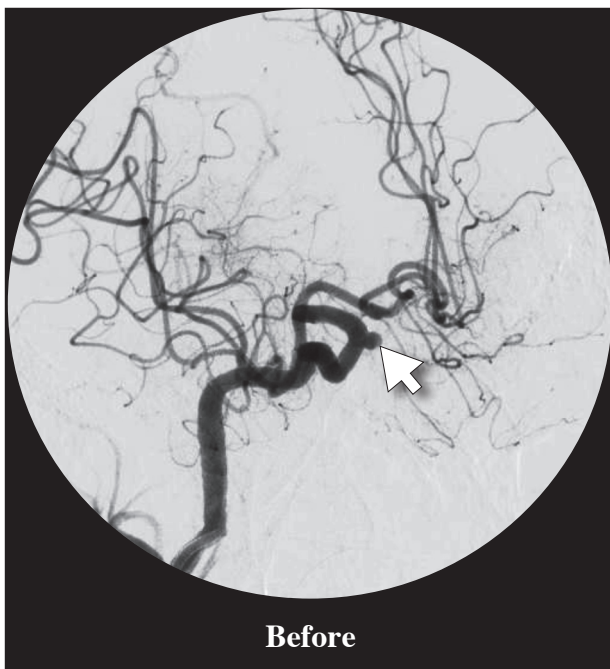

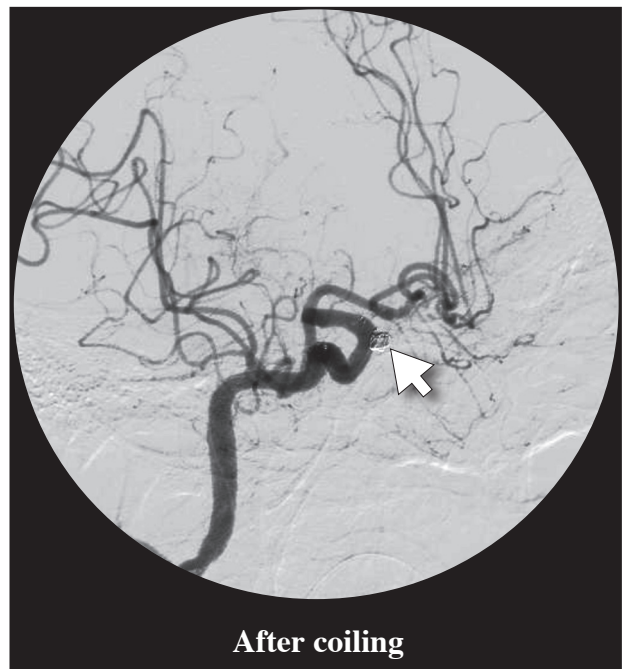

Case 2 : Ruptured aneurysm at carotid siphon



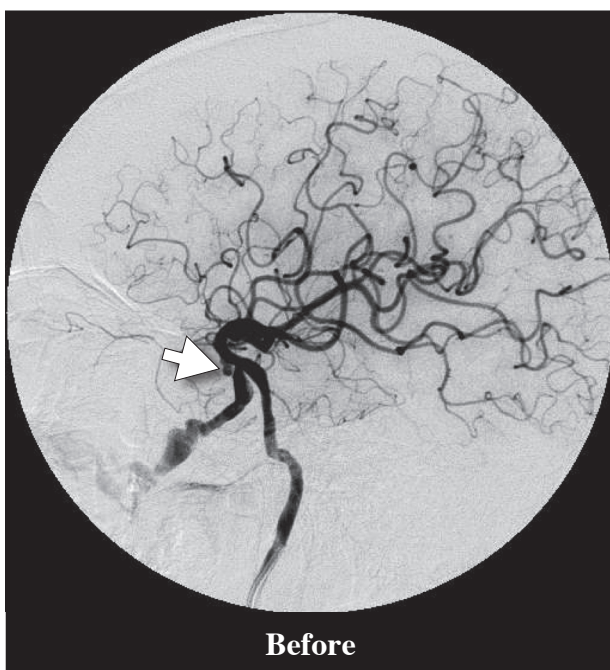

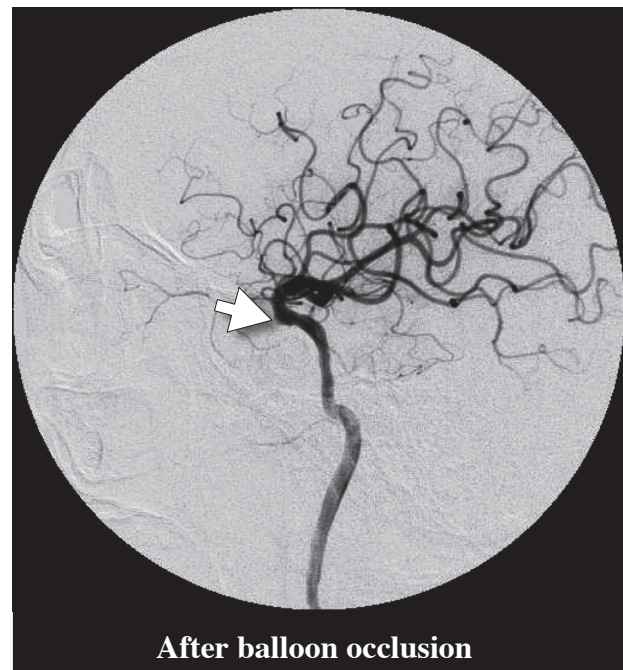

Case 3 : Basilar tip aneurysm



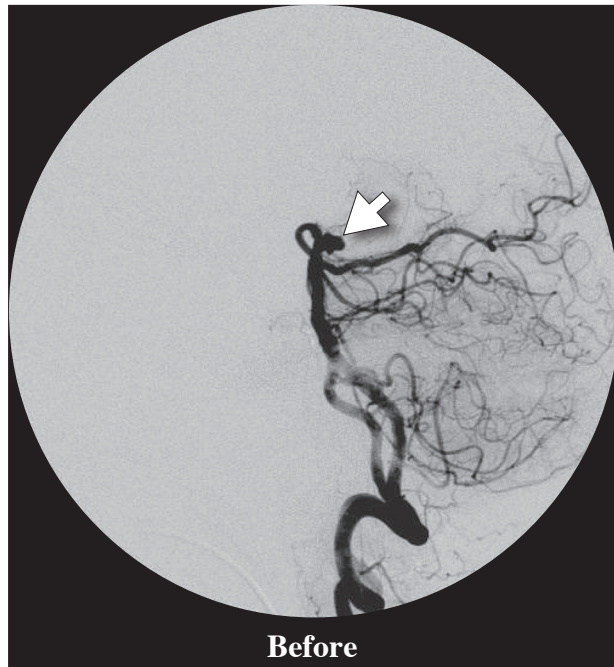

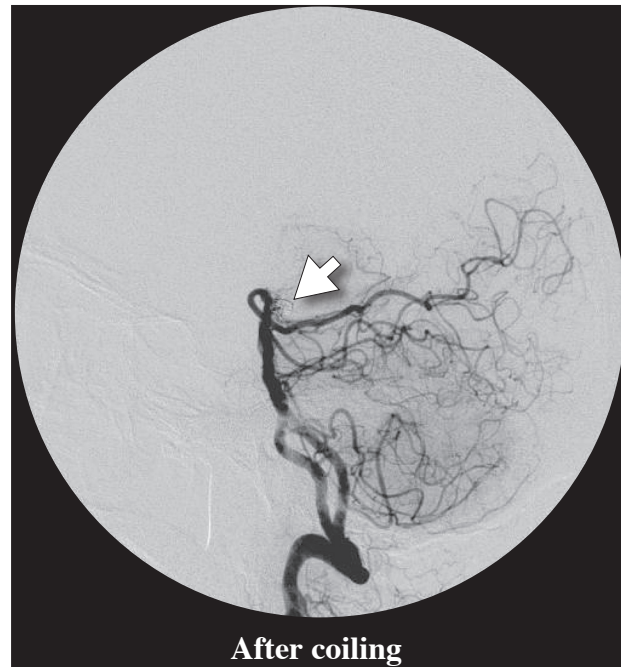

Case 4 : Aneurysm at internal carotid artery



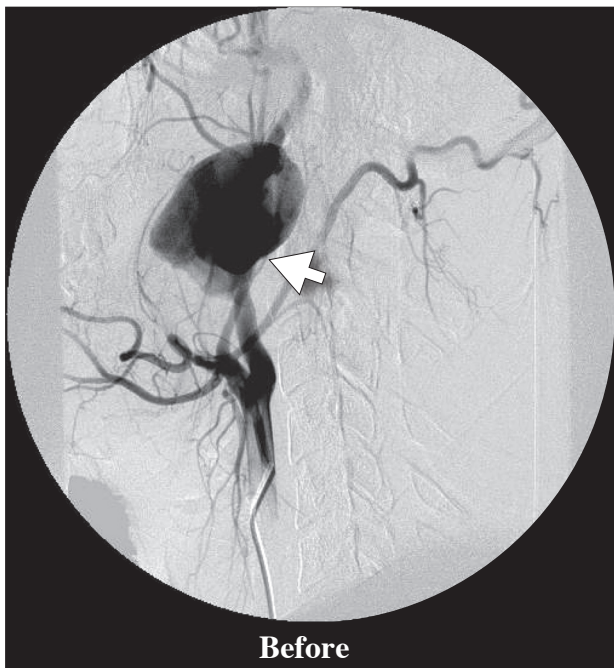

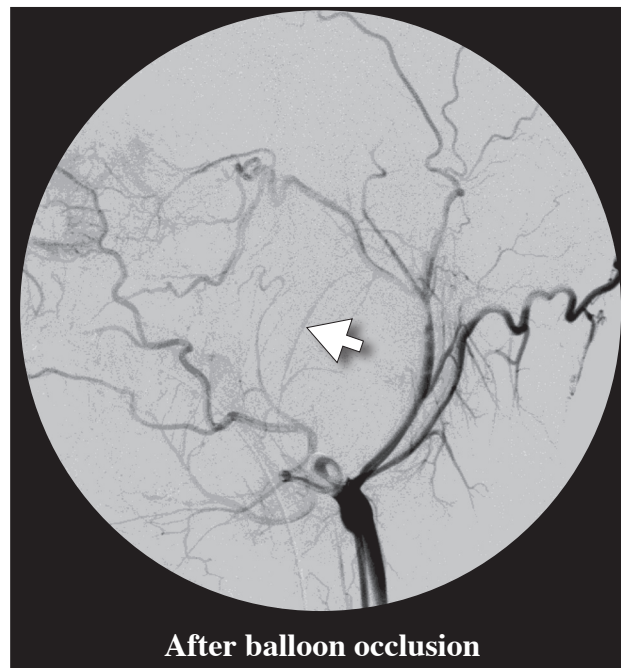

Case 5 : Arteriovenous malformation (AVM) at inferior alveolar artery



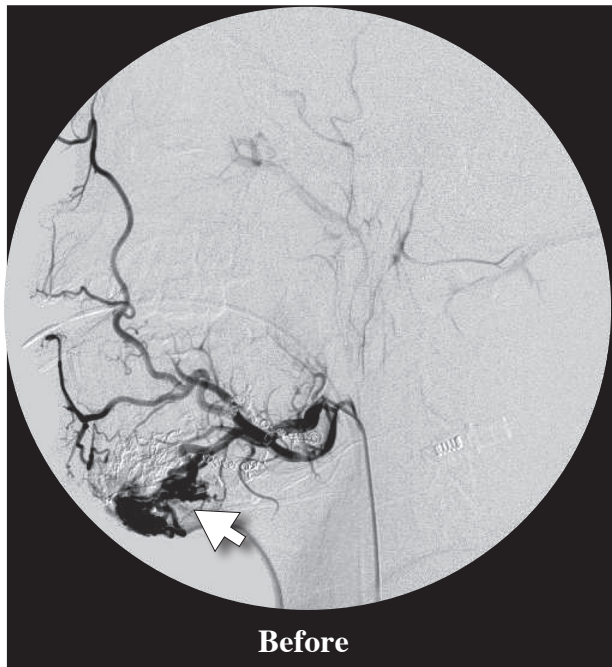

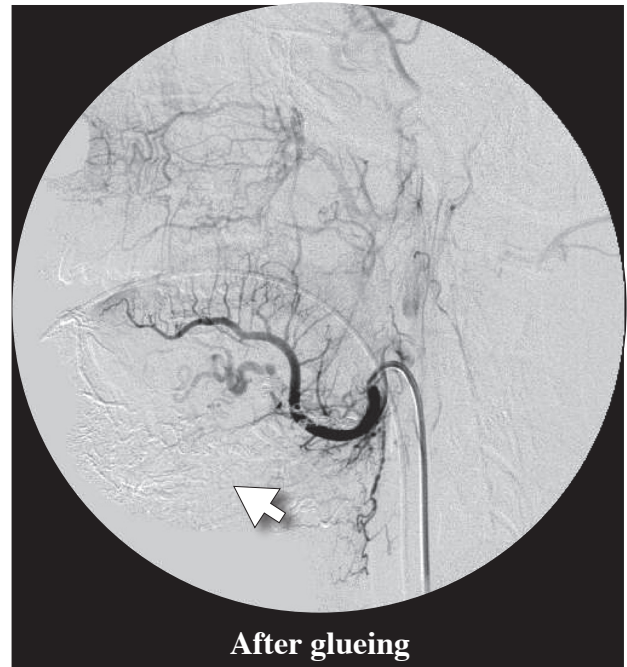

Case 6 : Arteriovenous malformation (AVM) at right antero-inferior cerebellar artery



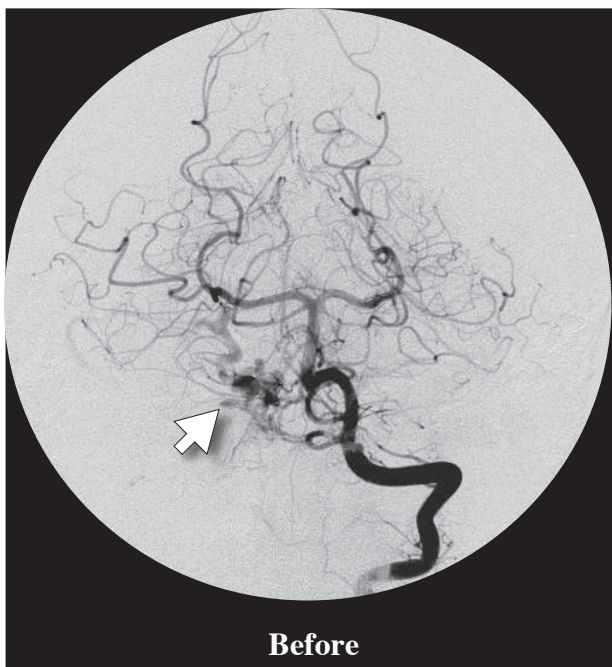

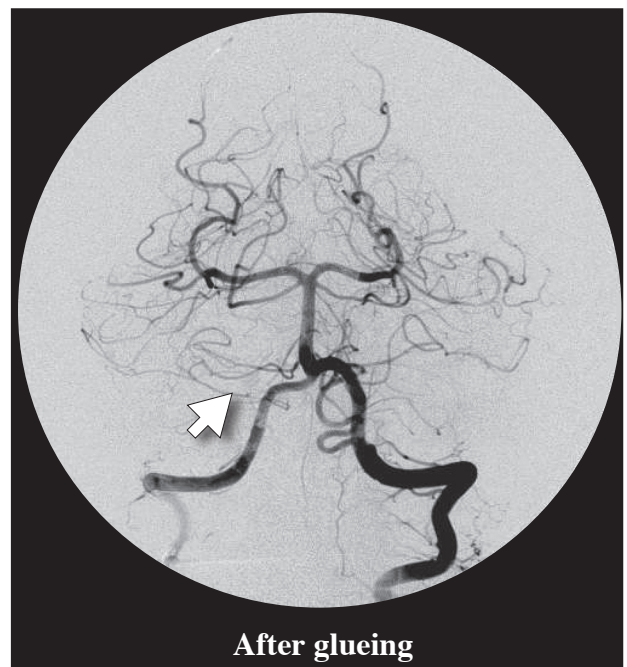

Case 7 : Internal carotid stenosis



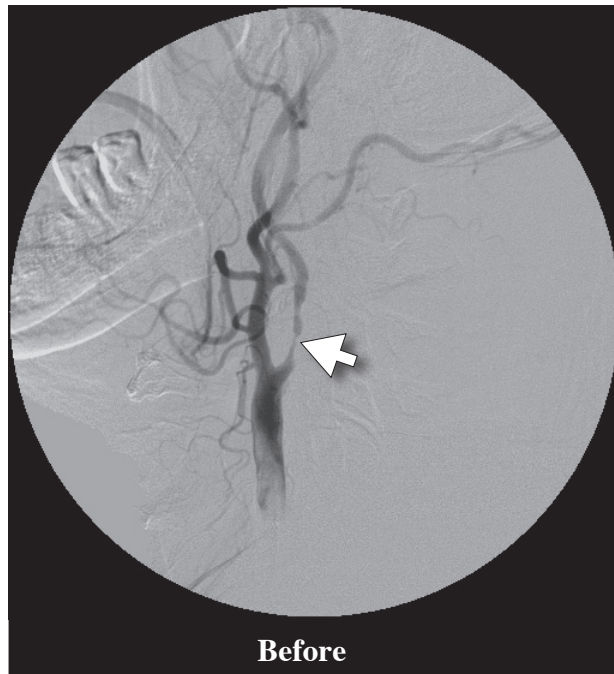

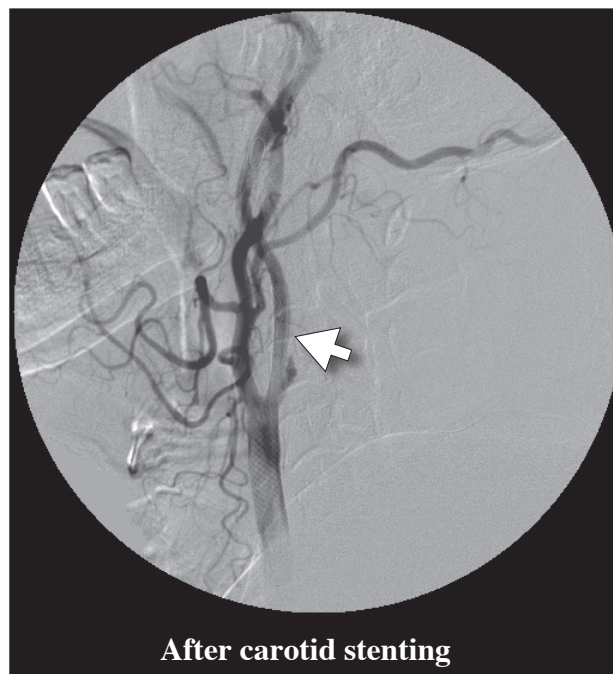

Case 8 : Arteriovenous malformation (AVM) at anterior spinal artery



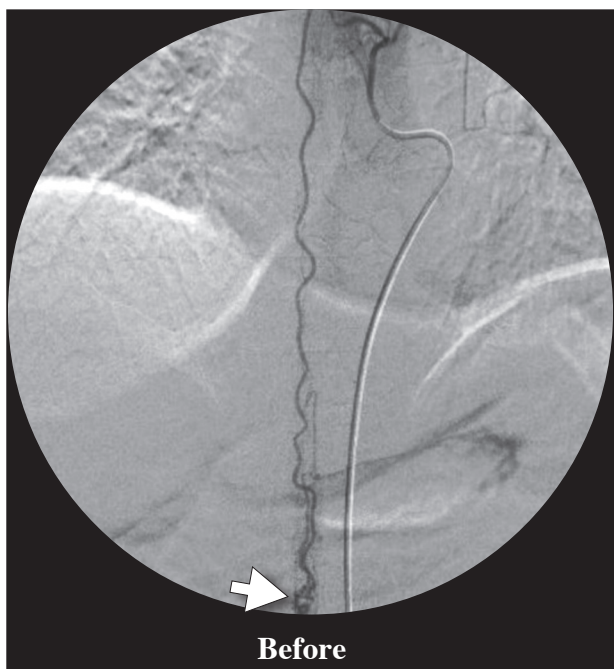

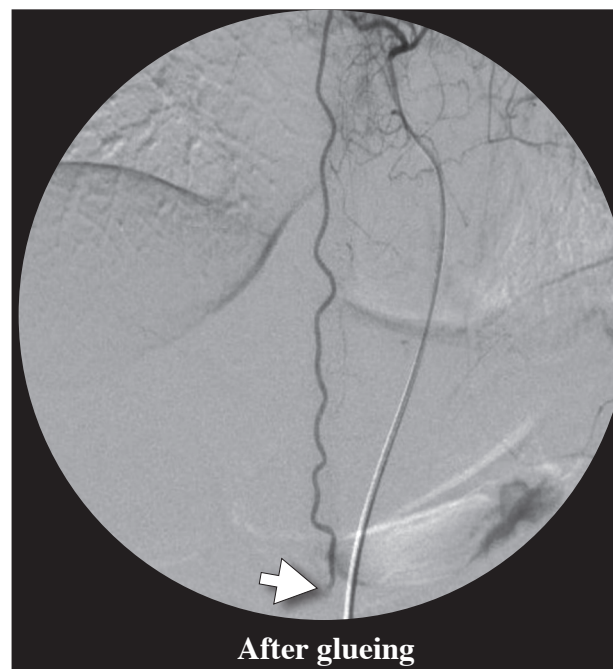

Body and Extremities - Vascular Intervention

by Bi-plan DSA @ The Bangkok Hospital

Komgrit Tanisaro MD¹, Dittapong Songsaeng MD¹,

Suwit Panyawong¹, Peerasak Panpeth¹, Nipaporn Mungmeuvai¹, Sukunya Krueklang¹, Pimlapat Chaiwongtorn¹

¹ Imaging Center, Bangkok Hospital, The Bangkok Hospital Group, Bangkok, Thailand.

Case 1 : Hemoptysis from right bronchial artery due to tuberculosis



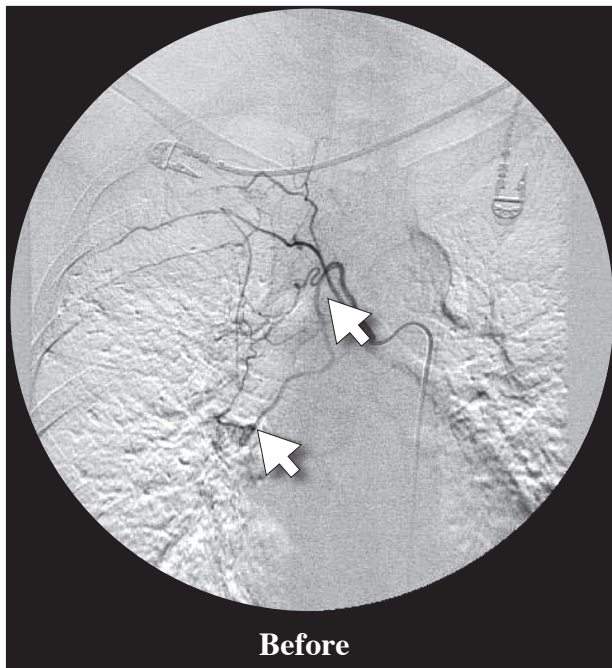

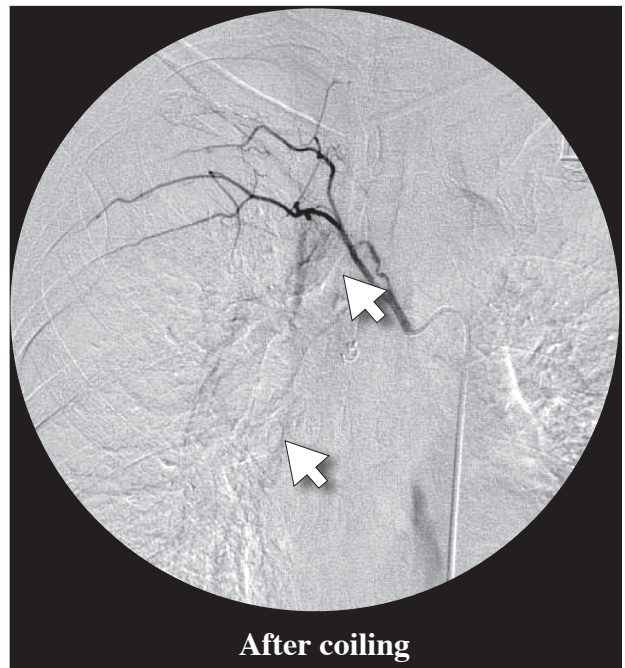

Case 2 : Gastrointestinal (GI) bleeding from false aneurysm of cystic artery post laparoscopic cholecystectomy



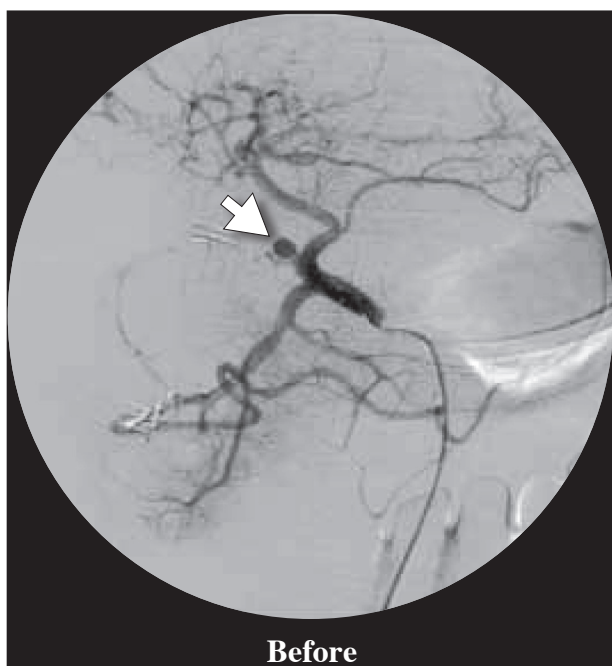

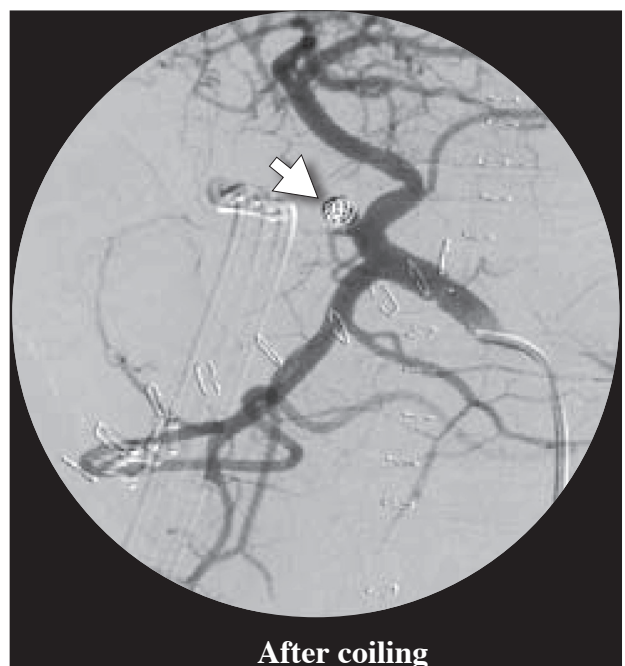

Case 3 : Gastrointestinal (GI) bleeding from false aneurysm of left hepatic artery post whipple operation

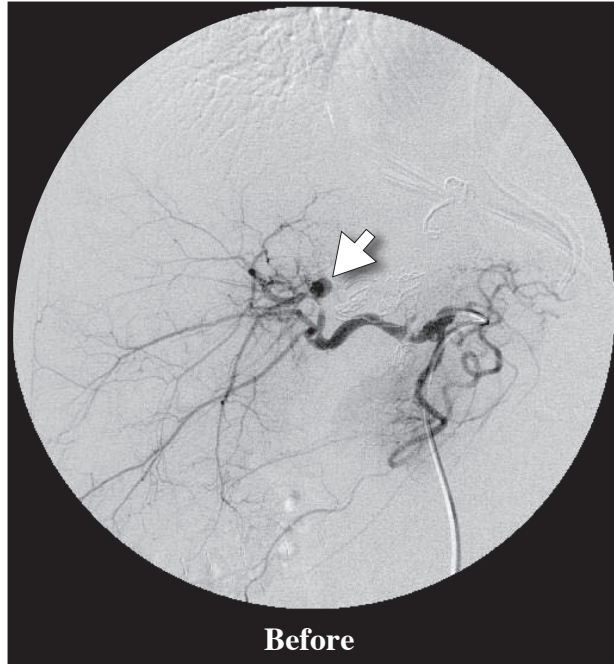

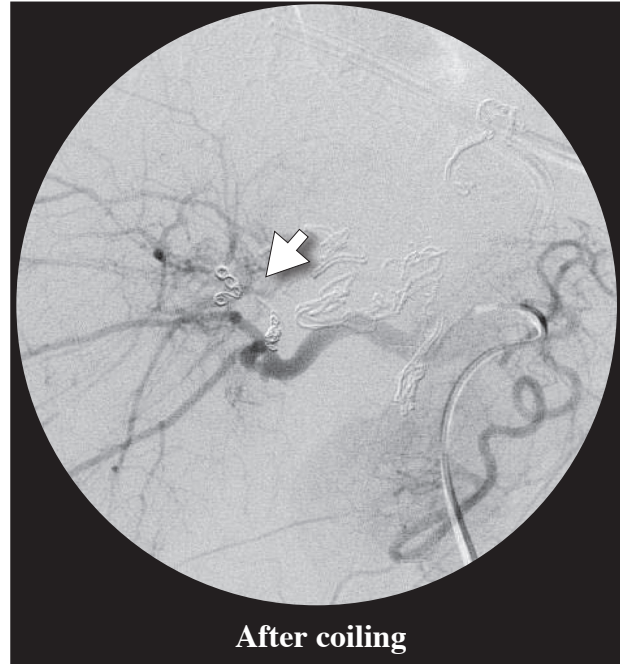

Case 4 : Lower gastrointestinal bleeding from marginal branches of left descending colic artery

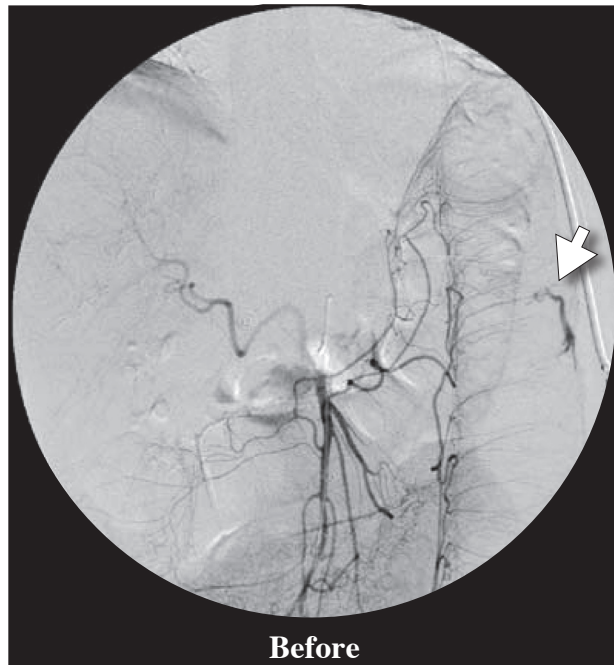

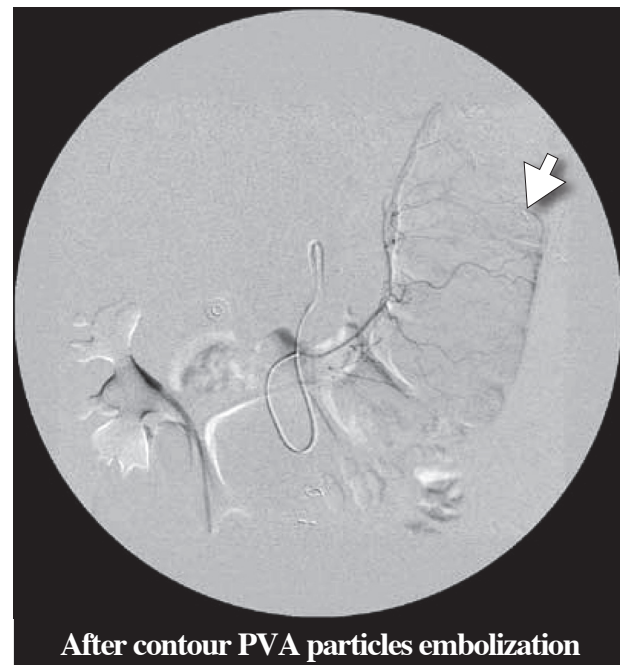

PVA = polyvinyl alcohol embolic

Case 5 : Bleeding per vagina from arteriovenous malformation (AVM) of left uterine artery



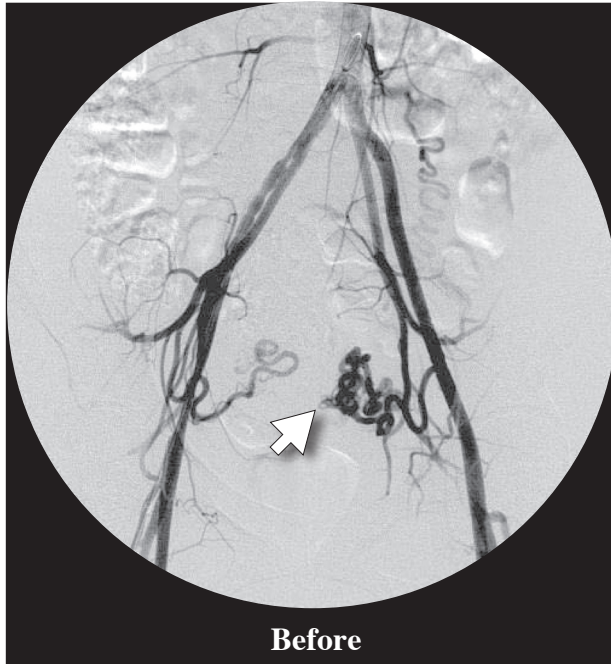

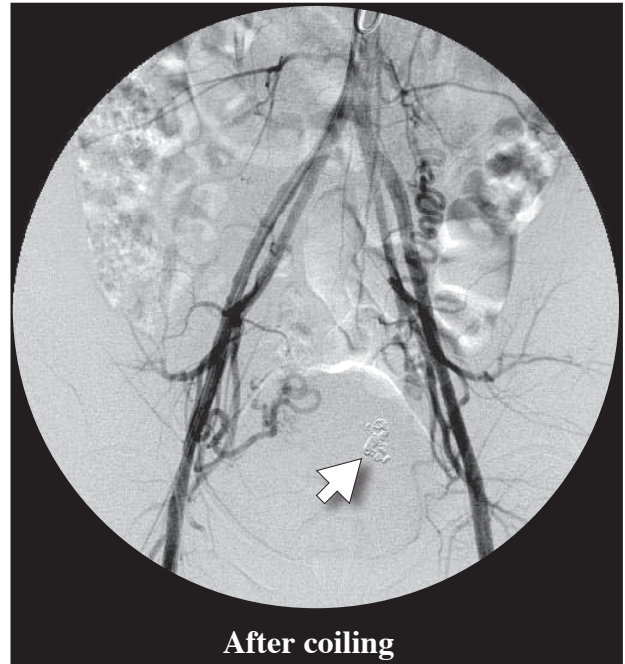

Case 6 : Abdominal aortic stenosis



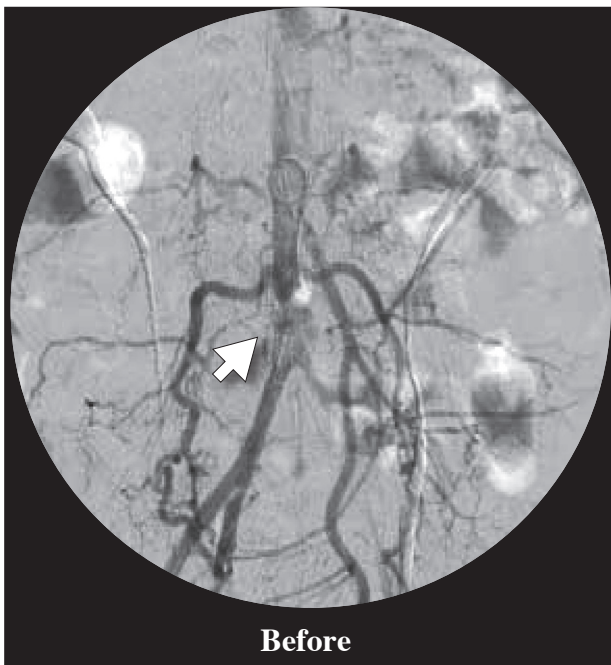

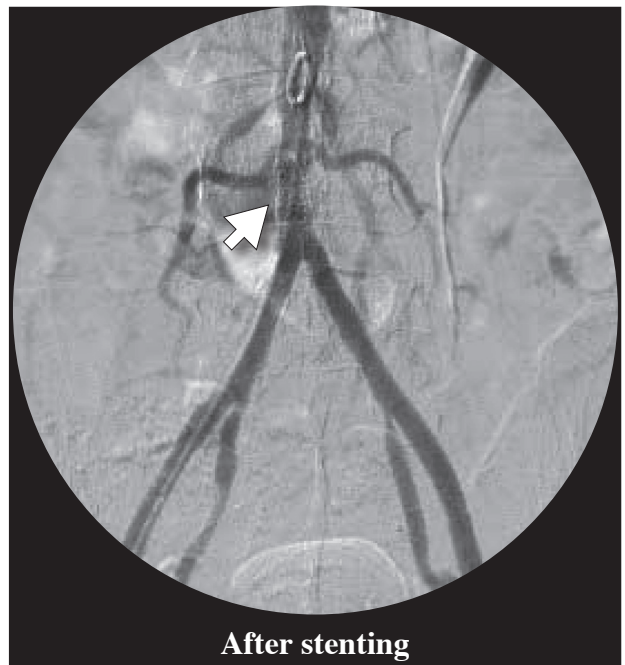

Case 7 : Stenosis at both common iliac arteries



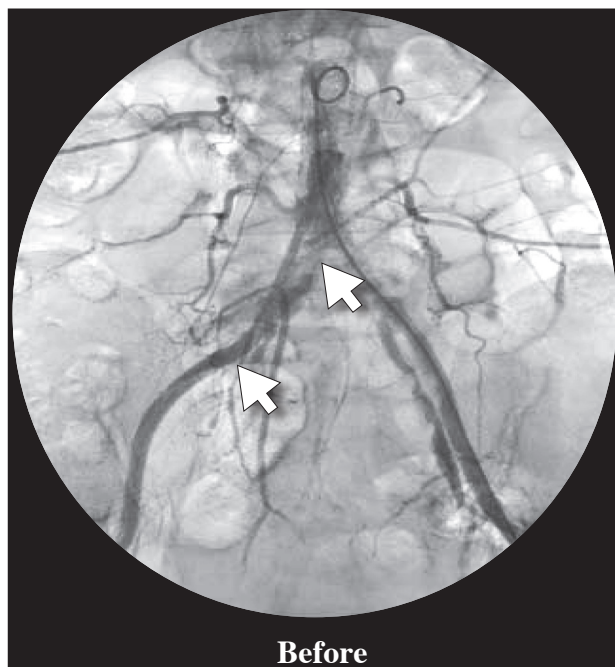

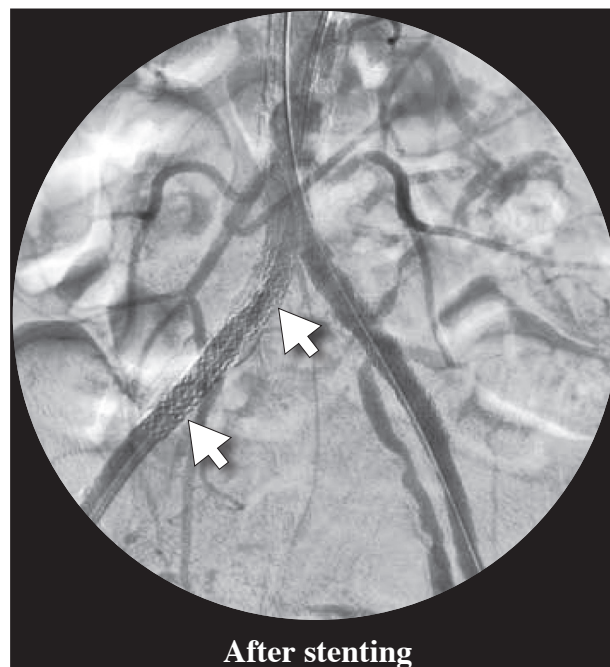

Case 8 : Stenosis of left femoral artery

