

Body and Extremities - Vascular Intervention

by Bi-plan DSA @ The Bangkok Hospital

Komgrit Tanisaro MD¹, Dittapong Songsaeng MD¹,

Suwit Panyawong¹, Peerasak Panpeth¹, Nipaporn Mungmeuvai¹, Sukunya Krueklang¹, Pimlapat Chaiwongtorn¹

¹ Imaging Center, Bangkok Hospital, The Bangkok Hospital Group, Bangkok, Thailand.

Case 1 : Hemoptysis from right bronchial artery due to tuberculosis

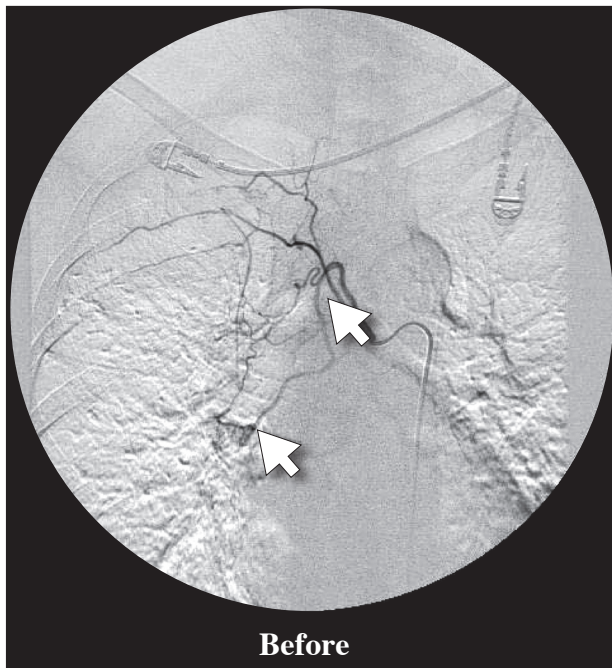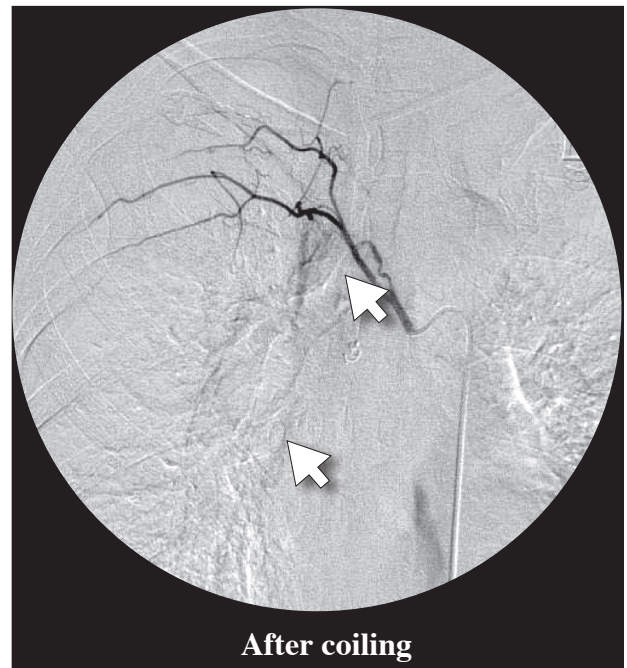

Case 2 : Gastrointestinal (GI) bleeding from false aneurysm of cystic artery post laparoscopic cholecystectomy

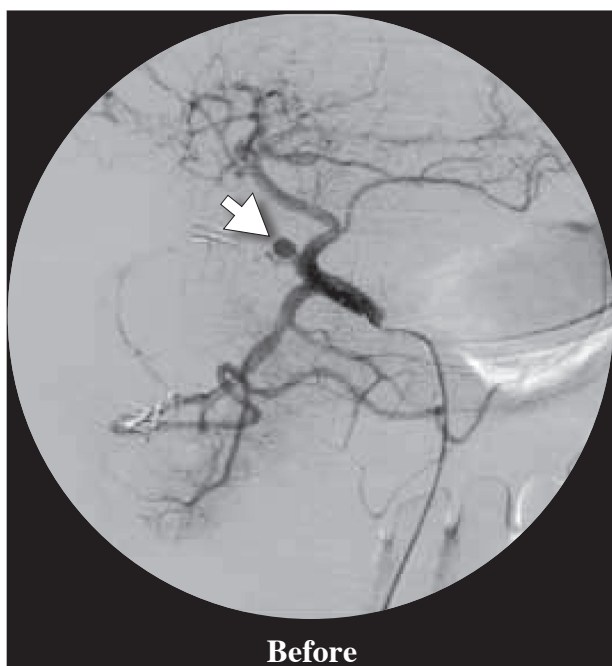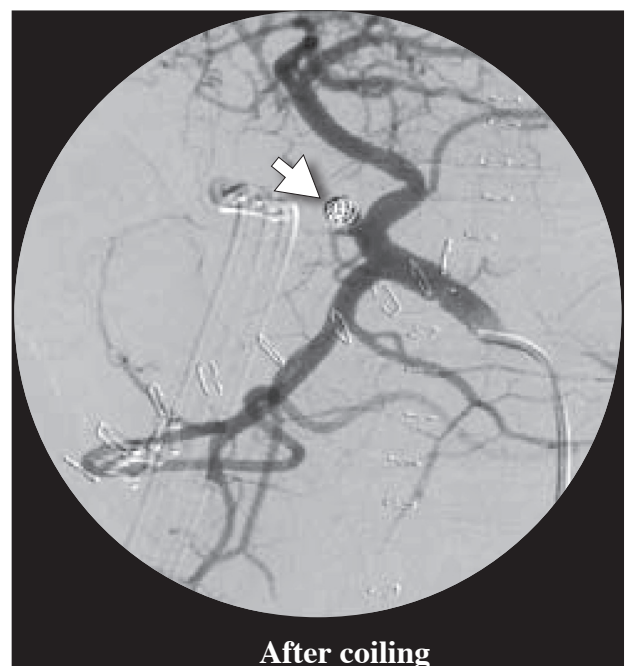

Case 3 : Gastrointestinal (GI) bleeding from false aneurysm of left hepatic artery post whipple operation

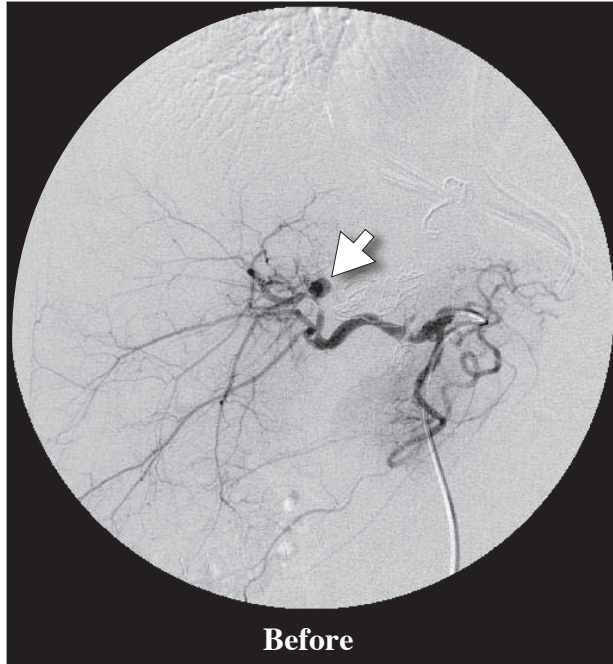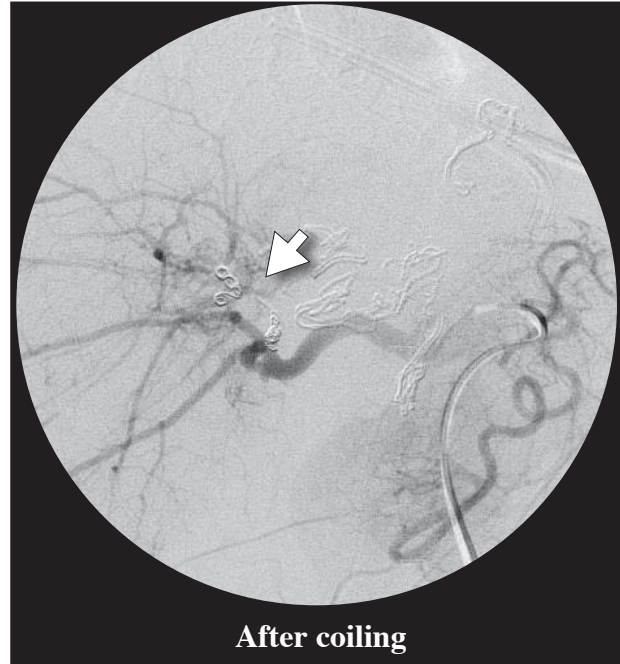

Case 4 : Lower gastrointestinal bleeding from marginal branches of left descending colic artery

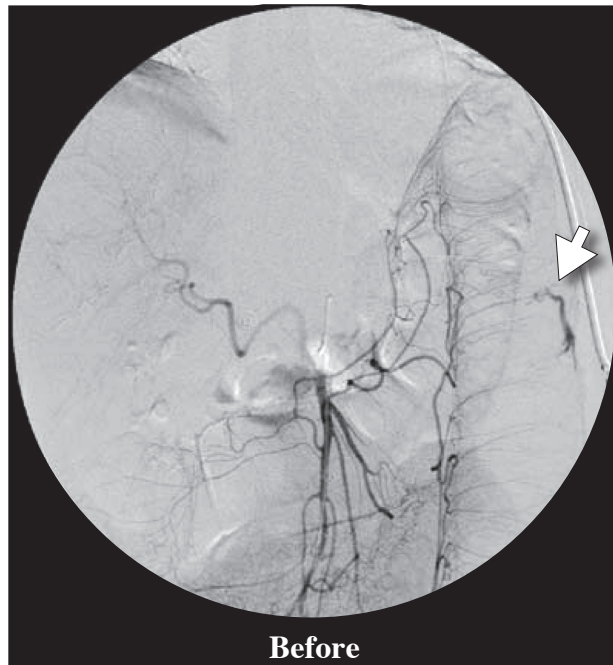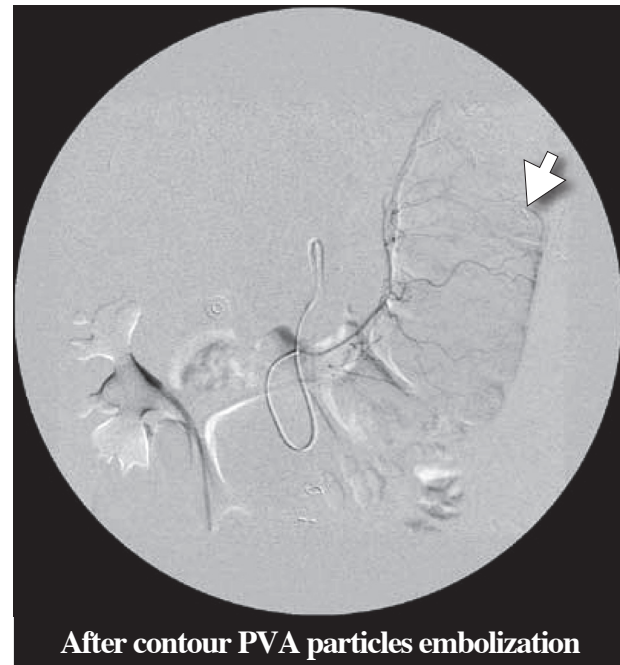

PVA = polyvinyl alcohol embolic

Case 5 : Bleeding per vagina from arteriovenous malformation (AVM) of left uterine artery

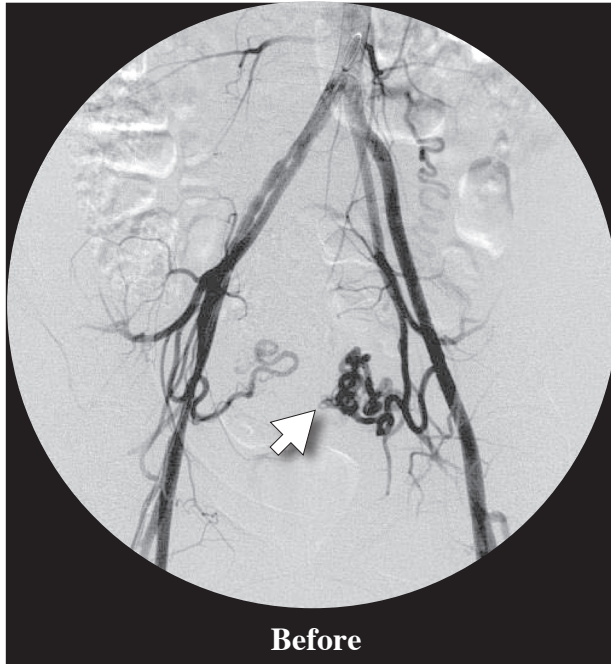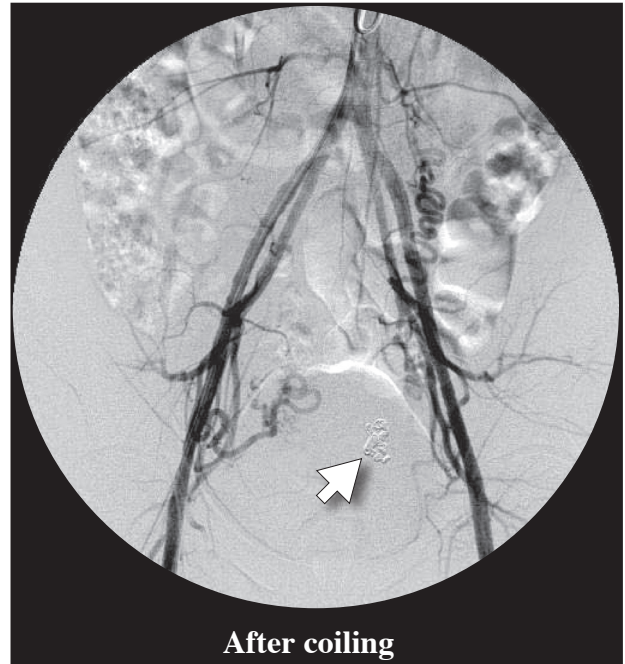

Case 6 : Abdominal aortic stenosis

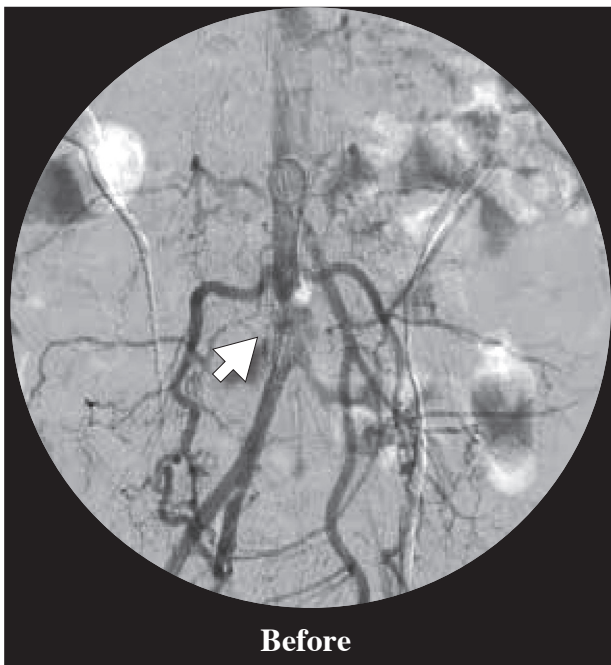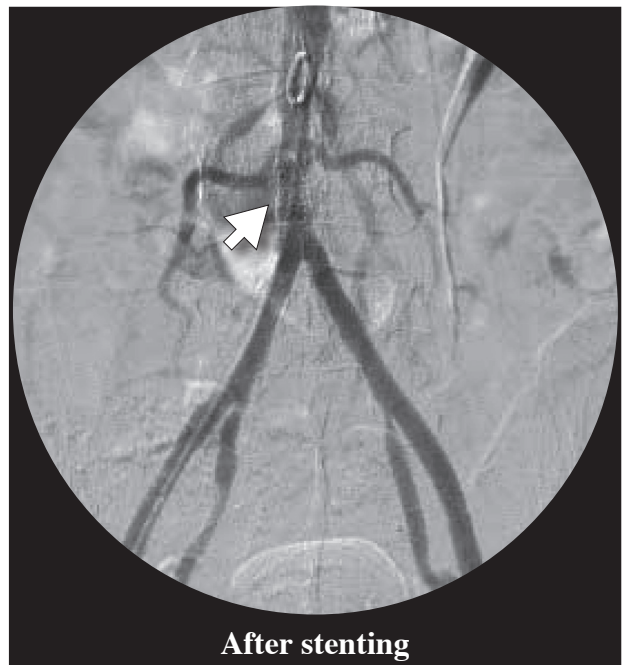

Case 7 : Stenosis at both common iliac arteries

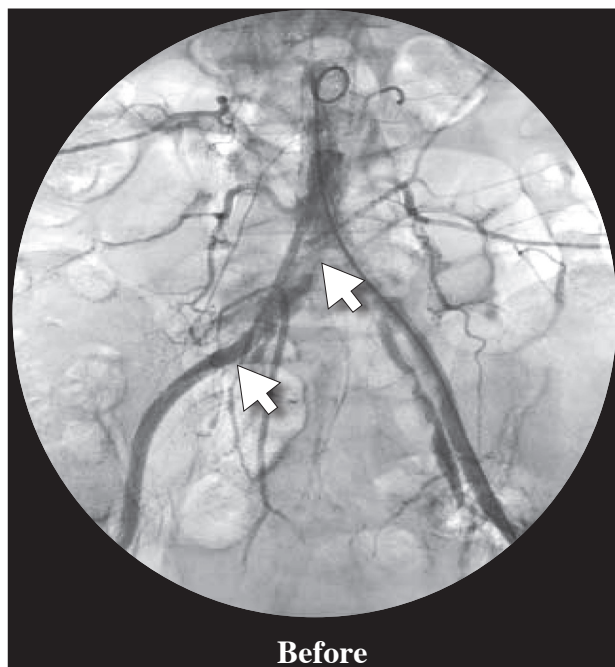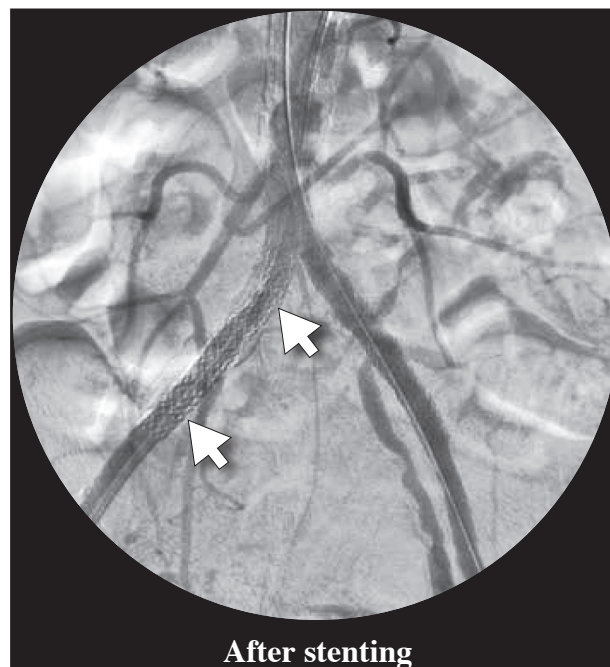

Case 8 : Stenosis of left femoral artery

